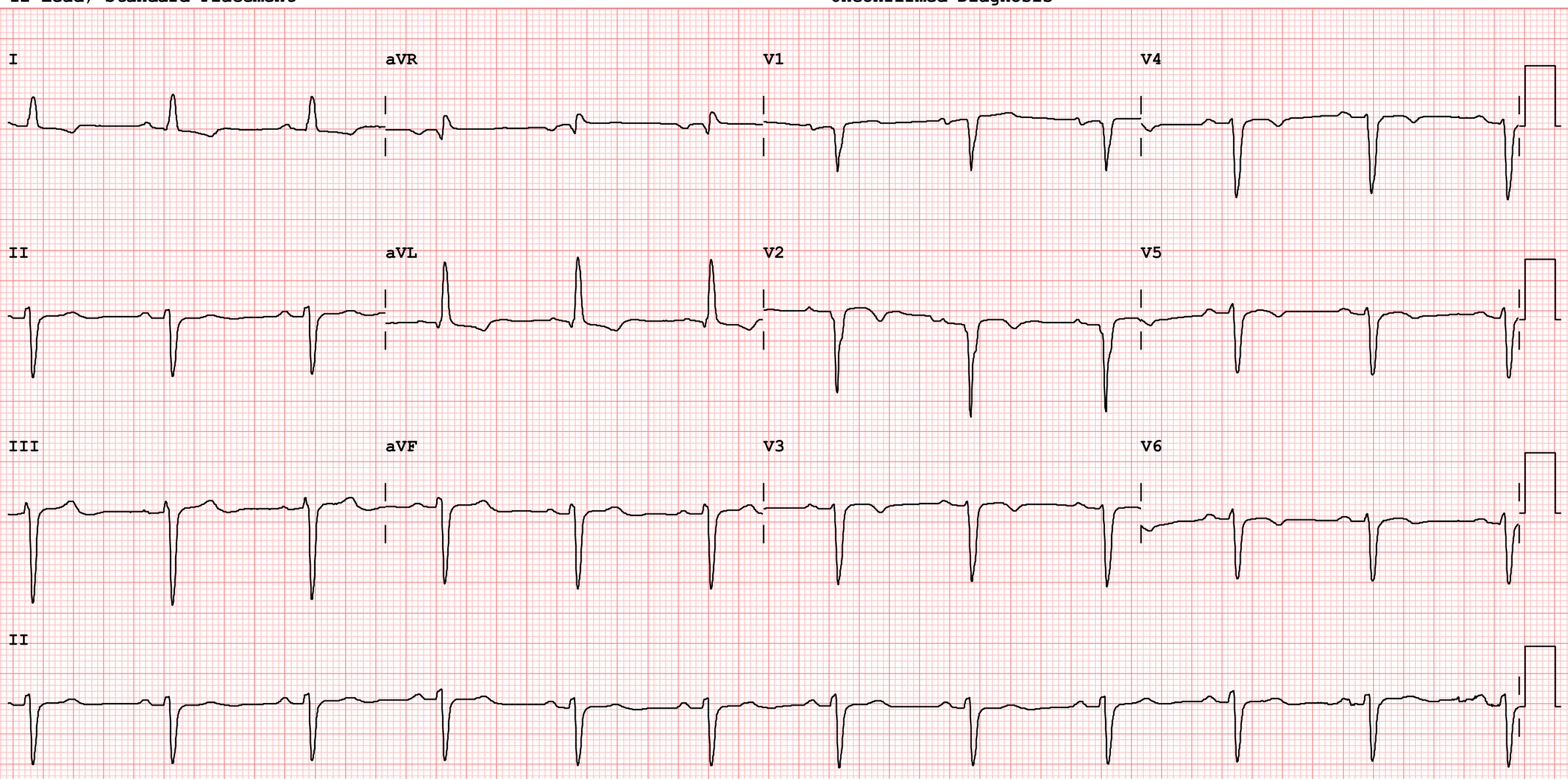
MOOSHAN SUDHARSHAN 23/03/2021 17:17:26

54 Years Male SRINIVASA HEART CENTRE,HNK,WGL.

Rate	68	. SINUS RHYTHM.....normal P axis, V-rate 50- 99
RR	882	. LEFT ANTERIOR FASCICULAR BLOCK.....axis(240,-40), init forces inf
PR	177	. ANTERIOR INFARCT, AGE INDETERMINATE.....Q >35mS, T neg, in V2-V5
QRSD	111	. LATERAL LEADS ARE ALSO INVOLVED.....lat Q or ST-T abnormalities
QT	402	. BASELINE WANDER IN LEAD(S) V6
QTcB	428	
QTcF	419	
--AXIS--		
P	-29	
QRS	-64	
T	124	

- ABNORMAL ECG -

12 Lead; Standard Placement Unconfirmed Diagnosis



Device: Speed: 25 mm/sec Limb: 10 mm/mV Chest: 10.0 mm/mV F 60~ 0.15-150 Hz 100B CL P?